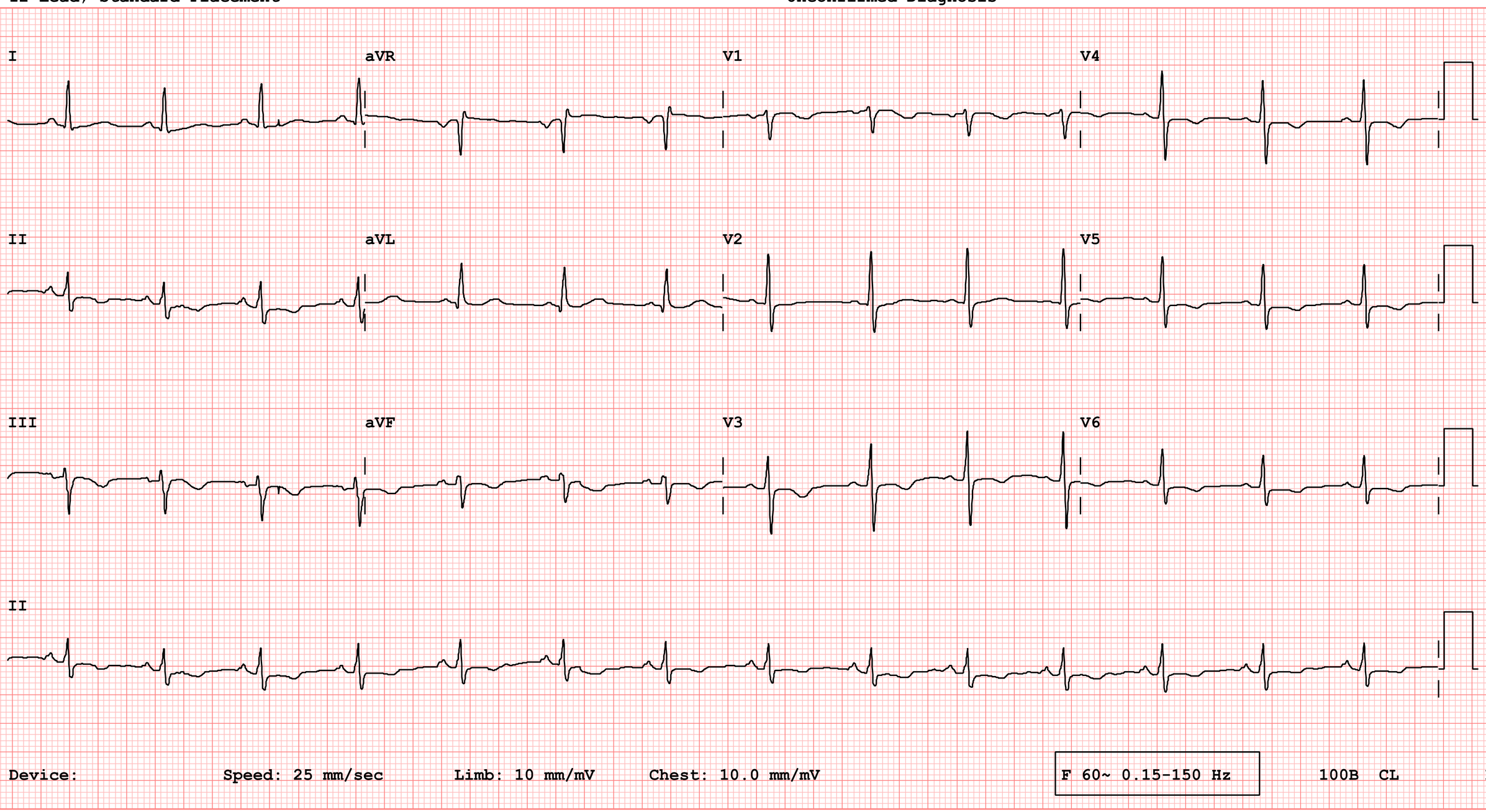
BOLLI VASAVI 21/05/2021 10:38:07

44 Years Female SRINIVASA HEART CENTRE,HNK,WGL.

Rate	86	. SINUS RHYTHM	normal P axis, V-rate 50- 99
RR	698	. BORDERLINE LEFT AXIS DEVIATION	QRS axis (-15,-29)
PR	133	. ABNORMAL R-WAVE PROGRESSION, EARLY TRANSITION	QRS area>0 in V2
QRSD	88	. NONSPECIFIC T ABNORMALITIES, DIFFUSE LEADS	T <-0.10mV, ant/lat/inf
QT	350		
QTcB	419		
QTcF	395		
--AXIS--			
P	28		
QRS	-19		
T	-66		

- ABNORMAL ECG -

12 Lead; Standard Placement Unconfirmed Diagnosis



Device: Speed: 25 mm/sec Limb: 10 mm/mV Chest: 10.0 mm/mV F 60~ 0.15-150 Hz 100B CL P?